

Imke Metz, MD
Sarah Traffehn
Katrin Straßburger-
Krogias, MD
Kathy Keyvani, MD
Markus Bergmann, MD
Kay Nolte, MD
Martin S. Weber, MD
Thorsten Bartsch, MD
Ralf Gold, MD
Wolfgang Brück, MD

*Neurol Neuroimmunol
Neuroinflamm*
2015;2:e99; doi: 10.1212/
NXL.0000000000000099

GLIAL CELLS EXPRESS NUCLEAR NRF2 AFTER FUMARATE TREATMENT FOR MULTIPLE SCLEROSIS AND PSORIASIS

OPEN

BG12 (Tecfidera) is an oral medication composed of dimethyl fumarate (DMF) that has been approved for the treatment of relapsing-remitting multiple sclerosis (MS). DMF has anti-inflammatory but also putative neuroprotective mechanisms of action. Neuroprotection is hypothesized to be mediated by activation of the nuclear factor (erythroid-derived 2)-related factor 2 (Nrf2) antioxidant pathway. Nrf2 nuclear translocation was shown in neurons, oligodendrocytes, and astrocytes in experimental autoimmune encephalomyelitis, an animal model of MS, as well as in astrocytes in vitro after DMF application.^{1,2} This nuclear translocation of the transcription factor Nrf2 promoted neuronal and astrocytic survival after oxidative stress in vitro.^{1,2} Oxidative stress is an important component leading to tissue destruction and neurodegeneration in MS pathology.³ To some degree Nrf2 is also induced as a natural response in MS brains, as has been shown in autopsy studies.¹

Thus far there is no proof of DMF-induced Nrf2 expression in situ in MS tissue. In the present study, we analyzed a biopsy specimen from a 33-year-old woman with relapsing-remitting MS who underwent more than 1 year of DMF treatment at a dosage of 240 mg twice a day. When the patient deteriorated, showing a severe right-sided homonymous hemianopsia, an MRI was performed, revealing a large enhancing lesion in the contralateral occipital lobe (figure, A–C). To exclude a possible CNS lymphoma unfolding during novel MS immunotherapy, a brain biopsy was performed 8 weeks after the last DMF dosage.

Histology showed an inactive inflammatory demyelinated MS lesion (figure, D–F). The patient stabilized after biopsy, showing only residual hemianopsia.

We identified the number of all Nrf2-positive nuclei irrespective of the cell type in our patient treated with DMF (figure, G) and compared the results with inactive demyelinated MS lesions from 6 patients not treated with DMF (figure, H). Higher numbers of Nrf2-positive nuclei were present in the patient treated with DMF (460/mm²) than in the control patients

with MS. The number of Nrf2-positive nuclei was more than 6-fold higher after DMF treatment (figure, H). We then performed double immunohistochemical stainings to identify Nrf2-positive cell populations. The strongest Nrf2 signal was found within astrocytes that showed nuclear and cytoplasmic Nrf2 expression (figure, I). Most oligodendrocytes presented with a cytoplasmic Nrf2 signal (figure, J), although single oligodendrocytes had a nuclear Nrf2 signal as well (not shown). Some macrophages/microglial cells showed a weak nuclear and cytoplasmic Nrf2 expression, whereas lymphocytes had a cytoplasmic Nrf2 expression only (not shown). Gray matter was not available for analysis.

Fumarates are a common therapy for the Th1-mediated skin disease psoriasis. The long-established medication, Fumaderm, is composed of 120 mg DMF and 95 mg ethylhydrogenfumarate. Single cases of progressive multifocal leukoencephalopathy (PML) in connection with Fumaderm treatment have been reported. We were able to enumerate Nrf2-positive nuclei in 3 PML lesions from patients with ongoing fumarate treatment (figure, H). Two patients showed higher numbers of Nrf2-positive nuclei (1,878/mm² and 1,464/mm²), and the last patient presented with similar numbers (104/mm²) as PML controls (mean of 4 lesions: 122 Nrf2-positive nuclei/mm²). Again, astrocytes showed the strongest Nrf2 signal.

In conclusion, the present results suggest that Nrf2 is translocated into nuclei after fumarate treatment. This may indicate that fumarates act by activating antioxidative pathways, as suggested by animal and cell culture experiments. Although our study is limited by the analysis of only 1 patient with MS and 3 patients with psoriasis undergoing fumarate treatment, the strong increase in the number of Nrf2-positive nuclei supports this hypothesis. It remains unclear why 1 patient with psoriasis did not show an increase in Nrf2-positive nuclei; this could be due to noncompliance in taking the medication. Caution is advised when interpreting our findings since “natural inflammation” in MS or PML may also cause an increase in Nrf2-expressing nuclei, reflecting a physiologic response.

We found nuclear Nrf2 expression predominantly in astrocytes. Prior studies in neurodegenerative

Figure Nuclear Nrf2 expression after fumarate therapy



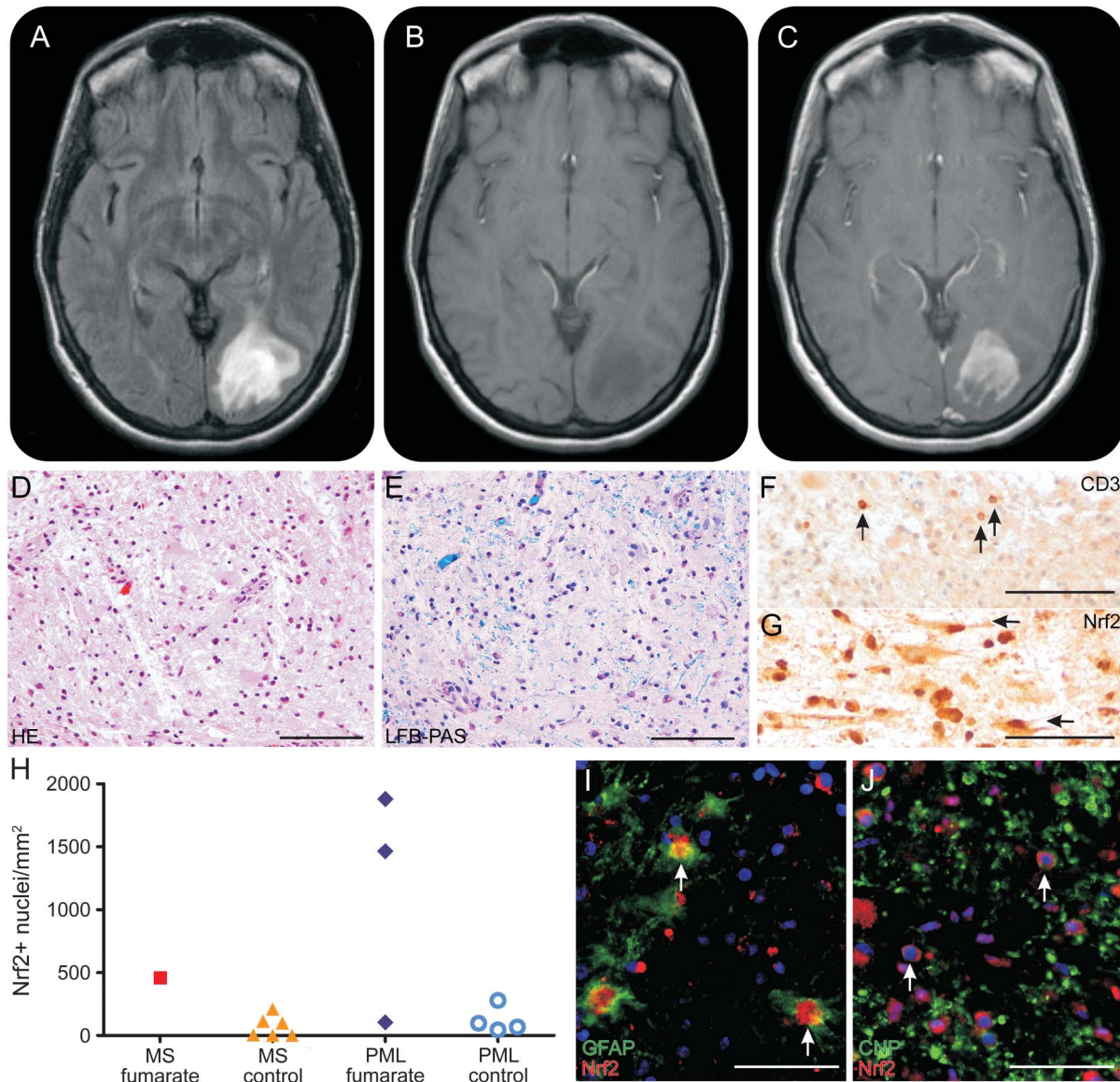

A new left occipital fluid-attenuated inversion recovery hyperintense (A), T1 hypointense (B), and gadolinium-enhancing lesion (C, T1 + gadolinium) under fumarate therapy for relapsing-remitting multiple sclerosis (MS) led to biopsy. The biopsy specimen shows an inactive demyelinated white matter lesion with macrophages and reactive astrocytes (D, hematoxylin & eosin). The lesion is demyelinated (E, Luxol fast blue/periodic acid-Schiff staining) without any signs of active myelin degradation. Only scant lymphocytic infiltrate is present (F, anti-CD3 staining, lymphocytes indicated by arrows). Numerous cells show nuclear factor (erythroid-derived 2)-related factor 2 (Nrf2) expression (G, anti-Nrf2 staining, Nrf2+ astrocytes indicated by arrows). Within this inflammatory demyelinated MS lesion, the Nrf2-positive nuclei were determined. Six-fold higher numbers of Nrf2-positive nuclei were found compared to MS controls (H). The strongest nuclear Nrf2 signals were present in astrocytes (I), whereas oligodendrocytes showed mostly a cytoplasmic Nrf2 staining (J). Furthermore, patients with psoriasis treated with fumarates showed higher numbers of Nrf2-positive nuclei than progressive multifocal leukoencephalopathy (PML) controls (H). Scale bars: D-G: 100 μ m, I and J: 50 μ m.

models such as Parkinson disease showed that effects via astrocytes may be critical for Nrf2-mediated neuroprotection.^{4,5} Downstream mechanisms of Nrf2 activation and nuclear translocation may include increased glutathione (GSH) levels in astrocytes.⁶ GSH represents the main cellular antioxidant against reactive oxygen species, thus defending oxidative stress. The effects of DMF are manifold and also include immunomodulatory and immunosuppressive effects, for example, the reduction of peripheral T

lymphocytes.⁶ Other pathways such as the nuclear factor- κ B activation are affected by DMF treatment.⁶ However, our results showing a nuclear translocation of Nrf2 after fumarate treatment may suggest that this neuroprotective pathway is important for mediating the therapeutic effects of fumarates.

From the Department of Neuropathology (I.M., S.T., M.S.W., W.B.), University Medical Center, Georg August University, Göttingen, Germany; Department of Neurology (K.S.-K., R.G.), St. Josef Hospital/Ruhr-University Bochum, Bochum, Germany; Institute of

Neuropathology (K.K.), University of Duisburg-Essen, Essen, Germany; Institute of Clinical Neuropathology (M.B.), Klinikum Bremen Mitte, Bremen, Germany; Department of Neuropathology (K.N.), Rheinisch-Westfälische Technische Hochschule Aachen, Aachen, Germany; and Department of Neurology (T.B.), Universitätsklinikum Schleswig-Holstein, Kiel, Germany.

Author contributions: Dr. Metz designed the study, acquired the data, analyzed and interpreted the data, and drafted and revised the manuscript. Sarah Traffehn acquired the data, interpreted the data, and critically revised the manuscript. Dr. Straßburger-Krogias, Dr. Keyvani, Dr. Bergmann, Dr. Nolte, Dr. Weber, and Dr. Bartsch interpreted the data critically and revised the manuscript. Dr. Gold and Dr. Brück designed the study, analyzed and interpreted the data, and critically revised the manuscript.

Study funding: W.B. and I.M. were supported by grants from the German Ministry for Education and Research (BMBF, "German Competence Network Multiple Sclerosis" [KKNMS], Pattern MS/NMO) as well as from Biogen Idec. T.B. was supported by the Deutsche Forschungsgemeinschaft (German Research Foundation) EXC 306 Inflammation at Interfaces.

Disclosure: I. Metz received speaker honoraria and travel grants from Biogen Idec, Bayer Healthcare, TEVA, Serono, and Novartis and received research support from Biogen Idec and German Ministry for Education and Research. S. Traffehn received speaker honoraria from Biogen Idec. K. Straßburger-Krogias and K. Keyvani report no disclosures. M. Bergmann is on the advisory board for Clinical Neuropathology. K. Nolte reports no disclosures. M.S. Weber is an academic editor for PLoS One. T. Bartsch was a guest editor for Neuroscience and an assistant editor for BMC Neurology and received research support from DFG SFB. R. Gold is on the scientific advisory boards for TEVA, Biogen Idec, Bayer Schering, and Novartis; received travel funding and/or speaker honoraria from Biogen Idec, TEVA, Bayer Schering, and Novartis; is on the editorial board for The American Journal of Pathology, Journal of Neuroimmunology, and Experimental Neurology; is an editor for Therapeutic Advances in Neurological Diseases; has consulted for Biogen Idec, ELAN, TEVA, and Chugai Inc; and received research support from TEVA, Biogen Idec, Bayer Schering, Merck Serono, and Novartis. W. Brück is on the scientific advisory board for Genzyme, Novartis, Biogen Idec Germany, and TEVA; received speaker honoraria from TEVA, Sanofi, Genzyme, Novartis, Merck Serono, Biogen Idec, and

Bayer; is on the editorial board for Acta Neuropathologica, Therapeutic Advances in Neurological Disorders, Multiple Sclerosis International, and Neuropathology and Applied Neurobiology; and received research support from the German Research Foundation, German Ministry for Science and Education. Go to Neurology.org/nn for full disclosure forms. The Article Processing Charge was paid by the authors.

This is an open access article distributed under the terms of the Creative Commons Attribution-Noncommercial No Derivative 3.0 License, which permits downloading and sharing the work provided it is properly cited. The work cannot be changed in any way or used commercially.

Received December 19, 2014. Accepted in final form February 27, 2015.

Correspondence to Dr. Metz: imetz@gwdg.de

1. Linker RA, Lee DH, Ryan S, et al. Fumaric acid esters exert neuroprotective effects in neuroinflammation via activation of the Nrf2 antioxidant pathway. *Brain* 2011;134:678–692.
2. Scannevin RH, Chollate S, Jung MY, et al. Fumarates promote cytoprotection of central nervous system cells against oxidative stress via the nuclear factor (erythroid-derived 2)-like 2 pathway. *J Pharmacol Exp Ther* 2012;341:274–284.
3. van Horssen J, Witte ME, Schreibelt G, et al. Radical changes in multiple sclerosis pathogenesis. *Biochim Biophys Acta* 2011;1812:141–150.
4. Kraft AD, Johnson DA, Johnson JA. Nuclear factor E2-related factor 2-dependent antioxidant response element activation by tert-butylhydroquinone and sulforaphane occurring preferentially in astrocytes conditions neurons against oxidative insult. *J Neurosci* 2004;24:1101–1112.
5. Chen PC, Vargas MR, Pani AK, et al. Nrf2-mediated neuroprotection in the MPTP mouse model of Parkinson's disease: critical role for the astrocyte. *Proc Natl Acad Sci USA* 2009;106:2933–2938.
6. Salmen A, Gold R. Mode of action and clinical studies with fumarates in multiple sclerosis. *Exp Neurol* 2014; 262:52–56.

Neurology[®] Neuroimmunology & Neuroinflammation

Glial Cells Express Nuclear Nrf2 After Fumarate Treatment for Multiple Sclerosis and Psoriasis

Imke Metz, Sarah Traffehn, Katrin Straßburger-Krogias, et al.
Neurol Neuroimmunol Neuroinflamm 2015;2;
DOI 10.1212/NXI.0000000000000099

This information is current as of April 2, 2015

Updated Information & Services	including high resolution figures, can be found at: http://nn.neurology.org/content/2/3/e99.full.html
References	This article cites 6 articles, 3 of which you can access for free at: http://nn.neurology.org/content/2/3/e99.full.html##ref-list-1
Subspecialty Collections	This article, along with others on similar topics, appears in the following collection(s): Multiple sclerosis http://nn.neurology.org/cgi/collection/multiple_sclerosis
Errata	An erratum has been published regarding this article. Please see next page or: /content/2/3/e116.full.pdf
Permissions & Licensing	Information about reproducing this article in parts (figures, tables) or in its entirety can be found online at: http://nn.neurology.org/misc/about.xhtml#permissions
Reprints	Information about ordering reprints can be found online: http://nn.neurology.org/misc/addir.xhtml#reprintsus

Neurol Neuroimmunol Neuroinflamm is an official journal of the American Academy of Neurology. Published since April 2014, it is an open-access, online-only, continuous publication journal. Copyright © 2015 American Academy of Neurology. All rights reserved. Online ISSN: 2332-7812.



CORRECTION

Glial cells express nuclear Nrf2 after fumarate treatment for multiple sclerosis and psoriasis

In the Clinical/Scientific Note “Glial cells express nuclear Nrf2 after fumarate treatment for multiple sclerosis and psoriasis” by I Metz et al. (*Neurology® Neuroimmunology & Neuroinflammation* 2015;2:e99), there is an error in the article processing charge (APC) note. The APC was paid by Göttingen University rather than the authors. The authors regret the error.