

Zuzana Liba, MD, PhD
Petr Sedlacek, MD
Vera Sebronova, MD
Alice Maulisova, MA
Bertil Rydenhag, MD
Josef Zamecnik, MD
Martin Kyncl, MD
Pavel Krsek, MD

*Neurol Neuroimmunol
Neuroinflamm*
2017;4:e354; doi: 10.1212/
NXI.0000000000000354

ALEMTUZUMAB AND INTRATHECAL METHOTREXATE FAILED IN THE THERAPY OF RASMUSSEN ENCEPHALITIS

OPEN

Rasmussen encephalitis (RE) is a rare but devastating unihemispheric brain disorder that often affects children.¹ The clinical picture is characterized by intractable focal epilepsy and progressive decline of functions associated with the affected hemisphere.² Despite its known inflammatory background and T-cell involvement, immunotherapy appears to slow rather than halt disease progression, and hemispherotomy appears to be the only solution for intractable epilepsy.^{1–4} A potential early therapeutic window has been suggested, and new therapeutic agents have become available.¹ A monoclonal antibody targeting CD52 that leads to long-term depletion of lymphocytes (alemtuzumab) has previously been considered as a possible treatment option for RE, but clinical data are limited.^{1,5}

Case report. A previously healthy, right-handed boy developed refractory epilepsy at the age of 7 years. Based on clinical, electroencephalographic, and neuroimaging features,³ he was diagnosed with RE of the dominant hemisphere at the age of 8 years. Unremarkable right-sided hemiparesis (pyramidal signs but no permanent weakness) and above-average intellectual capacity were described at that time. Video-EEG showed left-hemispheric epileptiform activity and multiple types of epileptic seizures, including epilepsy partialis continua (EPC) of the right hand. Brain MRI revealed mild left-hemispheric atrophy without any inflammatory signal changes or gadolinium enhancement (figure e-1A at Neurology.org/nn). Blood-brain barrier failure was observed, with no pleocytosis in the CSF. Common immunotherapy that was escalated as displayed in figure 1 was applied during the first year of the therapy. Despite this, brain MRI showed new signal changes (figure e-1B) and the boy suffered from refractory epilepsy and deteriorated.

Thus, further escalation of the immunosuppression was applied. According to our previous experience with a different diagnosis, IV treatment with alemtuzumab (total dose of 0.75 mg/kg for 3

consecutive days) was combined with intrathecal administration of methotrexate (MTX) (12 mg for a single dose).⁶ Finally, tacrolimus was switched to mycophenolate mofetil because of its side effects and ineffectiveness.

The administration of alemtuzumab was complicated by an unexpected severe systemic reaction and hyperpyrexia that required intensive care for 21 days. Sedation, physical cooling, ventilation support, and high doses of IV immunoglobulin were required to manage this situation. After that, a change in disease course was observed. There were no clinical seizures apart from a fine EPC in the right hand, and overall cognitive performance (in particular psychomotor speed, attention, and verbal fluency) was improved. Brain MRI revealed a regression of the inflammatory changes (figure e-1C). An additional dose of intrathecal MTX was administered to strengthen the positive effect. Unfortunately, a clinical relapse characterized by clustering seizures, accentuated right-side hemiparesis (in terms of muscle weakness) and aphasia occurred 8 weeks later; however, repeating the intrathecal MTX led to prompt stabilization. Thus, we continued to repeat the intrathecal therapy with gradually extending intervals and clinical stabilization was reached for 6 months. Nevertheless, when we extended the intervals up to a maximum of 3 months, new flares of the disease occurred (figure 1, figure e-1D). Severe lymphopenia in the peripheral blood and the absence of lymphocytes in the CSF persisted throughout the entire time regardless of clinical relapses. Hemispherotomy was finally performed 2 months after the last dose of intrathecal MTX, when the boy reached 10 years of age and was in a phase of clinical stabilization. At the time of surgery, he had preserved function of the right hand, walked independently, spoke in sentences, and had no seizures apart from an EPC of the right hand. Brain MRI showed ongoing atrophy but no inflammatory signal changes (figure e-1E). Brain biopsies collected from different lobes showed similar unremarkable inflammatory changes, including mild astrogliosis and scattered lymphocytic perivascular infiltration with CD8⁺ T-cell predominance (figure e-1G). Severe neurologic sequelae were

Supplemental data
at Neurology.org/nn

Figure 1 Timeline of immunotherapy and clinical course



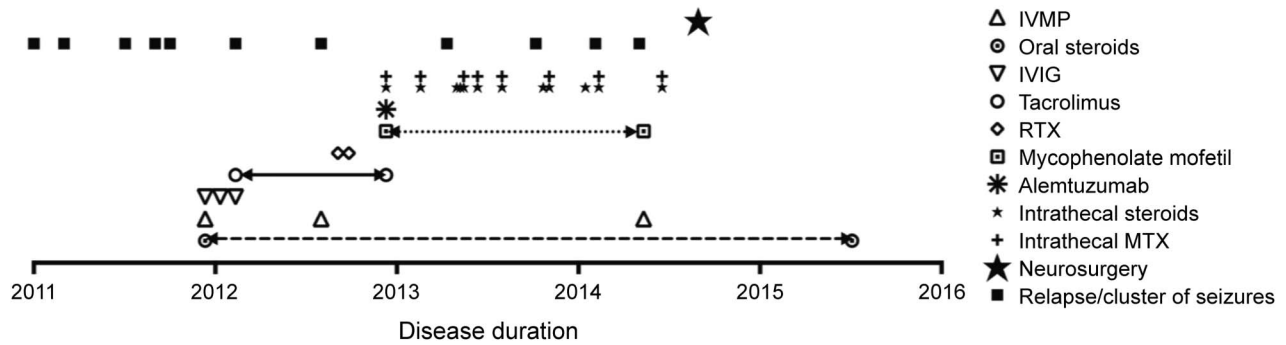

The timeline of multiple drugs is displayed in the figure. Clinical clusters of epileptic seizures with the need for hospitalization are marked. The concurrent treatment with antiepileptic drugs and anti-infective prophylaxis is not indicated. Common immunotherapy was applied at the beginning as follows: (1) IVMP followed by a slow oral steroid taper, (2) high doses of monthly repeated IVIG, and (3) tacrolimus—the dose was titrated according to its levels. Because of ongoing clinical deterioration and signs of neuroinflammation on MRI, (4) RTX was added. Despite this, the cognitive and motor deterioration slowly progressed. Thus, a novel approach of further escalation of the immunosuppression was applied as follows: (5) IV alemtuzumab, (6) intrathecal MTX with intrathecal steroid. In addition, tacrolimus was switched to (7) mycophenolate mofetil. Finally, (8) hemispherotomy was performed, and the medication has been gradually tapered down. IVIG = IV immunoglobulin; IVMP = IV methylprednisolone; MTX = methotrexate; RTX = rituximab.

observed after the neurosurgery, as expected (figure e-1F). At 18 months after the surgery, the patient has no functional use of the right hand, hardly walks, and speaks in very simple sentences. He is seizure free and attends school with special assistance.

Discussion. Extremely demanding therapeutic effort was performed in an attempt to prevent hemispherotomy of the dominant hemisphere in a boy with RE and a mild neurologic deficit. Although the cause of RE remains elusive, T cells are involved in the pathology.¹ The aim of our combined therapy was to deplete T cells from the peripheral blood and influence the inflammatory process behind the blood-brain barrier.⁵ However, the boy experienced a life-threatening systemic reaction immediately after alemtuzumab administration and later on, the clinical stabilization seemed to be dependent on intrathecal MTX. It was not possible to continue with this therapy because of its known cumulative side effects and neurotoxicity. We believe the brain biopsy demonstrated that it was possible to temporarily control brain inflammation, but at the cost of inappropriate risks. We hypothesize that our aggressive immunotherapy failed for the following reasons: (1) we missed the early therapeutic window^{1,7}; (2) the pathology of RE is more complex, and the immunosuppression was not enough to cure the disease.¹

From the Department of Pediatric Neurology (Z.L., V.S., A.M., P.K.), Department of Pediatric Hematology and Oncology (P.S.), Department of Pathology and Molecular Medicine (J.Z.), Department of Radiology (M.K.), Charles University, 2nd Faculty of Medicine and Motol University Hospital; Department of Clinical Psychology (A.M.), Charles University, Faculty of Arts, Prague, Czech Republic; and Institute of Neuroscience and Physiology

(B.R.), Department of Clinical Neuroscience, Sahlgrenska Academy at the University of Gothenburg, Sweden.

Author contributions: Z.L.: concept and design, analysis and interpretation, and critical revision for important intellectual content. P.S.: concept and design and critical revision for important intellectual content. V.S. and A.M.: acquisition of data. B.R.: acquisition of data and analysis and interpretation. J.Z. and M.K.: acquisition of data. P.K.: analysis and interpretation and supervision.

Acknowledgment: The authors thank Michal Tichy for management of neurosurgery and Vladimir Komarek for his support.

Study funding: “Neuron for Science Support” foundation.

Disclosure: Z. Liba received research support from Neuron for Science Support Foundation. P. Sedlacek, V. Sebronova, A. Maulisova, and B. Rydenhag report no disclosures. J. Zamecnik serves as Editor-in-Chief for Czecho-Slovak Pathology. M. Kyncl and P. Krsek report no disclosures. Go to Neurology.org/nm for full disclosure forms. The Article Processing Charge was funded by the University Hospital Motol.

This is an open access article distributed under the terms of the Creative Commons Attribution-NonCommercial-NoDerivatives License 4.0 (CC BY-NC-ND), which permits downloading and sharing the work provided it is properly cited. The work cannot be changed in any way or used commercially without permission from the journal.

Received January 18, 2017. Accepted in final form April 6, 2017.

Correspondence to Dr. Liba: zuzana.liba@fmotol.cz

1. Varadkar S, Bien CG, Kruse CA, et al. Rasmussen’s encephalitis: clinical feature, pathology and treatment advances. *Lancet Neurol* 2014;13:195–205.
2. Olson HE, Lechpammer M, Prabhu SP, et al. Clinical application and evaluation of the Bien diagnostic criteria for Rasmussen encephalitis. *Epilepsia* 2013;54:1753–1760.
3. Bien CG, Schramm J. Treatment of Rasmussen encephalitis half a century after its initial description: promising prospects and dilemma. *Epilepsy Res* 2009;86:101–112.
4. Thilo B, Stingele R, Knudsen K, et al. A case of Rasmussen encephalitis treated with rituximab. *Nat Rev Neurol* 2009; 5:458–462.
5. Ruck T, Afzali AM, Lukat KF, et al. ALAIN01-Alemtuzumab in autoimmune inflammatory neurodegeneration: mechanisms

- of action and neuroprotective potential. *BMC Neurol* 2016; 16:34.
6. Liba Z, Sebronova V, Komarek V, Sediva A, Sedlacek P. Prevalence and treatment of anti-NMDA receptor encephalitis. *Lancet Neurol* 2013;12:424–425.
 7. Liba Z, Muthaffar O, Tang J, et al. Rasmussen encephalitis: response of early immunotherapy in a case of immune-mediated encephalitis. *Neurol Neuroimmunol Neuroinflamm* 2015;2:e69. doi: 10.1212/NXI.0000000000000069.

Neurology® Neuroimmunology & Neuroinflammation

Alemtuzumab and intrathecal methotrexate failed in the therapy of Rasmussen encephalitis

Zuzana Liba, Petr Sedlacek, Vera Sebronova, et al.
Neurol Neuroimmunol Neuroinflamm 2017;4;
DOI 10.1212/NXI.0000000000000354

This information is current as of May 11, 2017

Neurol Neuroimmunol Neuroinflamm is an official journal of the American Academy of Neurology. Published since April 2014, it is an open-access, online-only, continuous publication journal. Copyright © 2017 The Author(s). Published by Wolters Kluwer Health, Inc. on behalf of the American Academy of Neurology.. All rights reserved. Online ISSN: 2332-7812.



Updated Information & Services	including high resolution figures, can be found at: http://nn.neurology.org/content/4/4/e354.full.html
Supplementary Material	Supplementary material can be found at: http://nn.neurology.org/content/suppl/2017/05/12/4.4.e354.DC1
References	This article cites 7 articles, 0 of which you can access for free at: http://nn.neurology.org/content/4/4/e354.full.html##ref-list-1
Citations	This article has been cited by 1 HighWire-hosted articles: http://nn.neurology.org/content/4/4/e354.full.html##otherarticles
Subspecialty Collections	This article, along with others on similar topics, appears in the following collection(s): All Clinical Neurology http://nn.neurology.org/cgi/collection/all_clinical_neurology All Pediatric http://nn.neurology.org/cgi/collection/all_pediatric Autoimmune diseases http://nn.neurology.org/cgi/collection/autoimmune_diseases Status epilepticus http://nn.neurology.org/cgi/collection/status_epilepticus
Permissions & Licensing	Information about reproducing this article in parts (figures, tables) or in its entirety can be found online at: http://nn.neurology.org/misc/about.xhtml#permissions
Reprints	Information about ordering reprints can be found online: http://nn.neurology.org/misc/addir.xhtml#reprintsus

Neurol Neuroimmunol Neuroinflamm is an official journal of the American Academy of Neurology. Published since April 2014, it is an open-access, online-only, continuous publication journal. Copyright © 2017 The Author(s). Published by Wolters Kluwer Health, Inc. on behalf of the American Academy of Neurology. All rights reserved. Online ISSN: 2332-7812.

